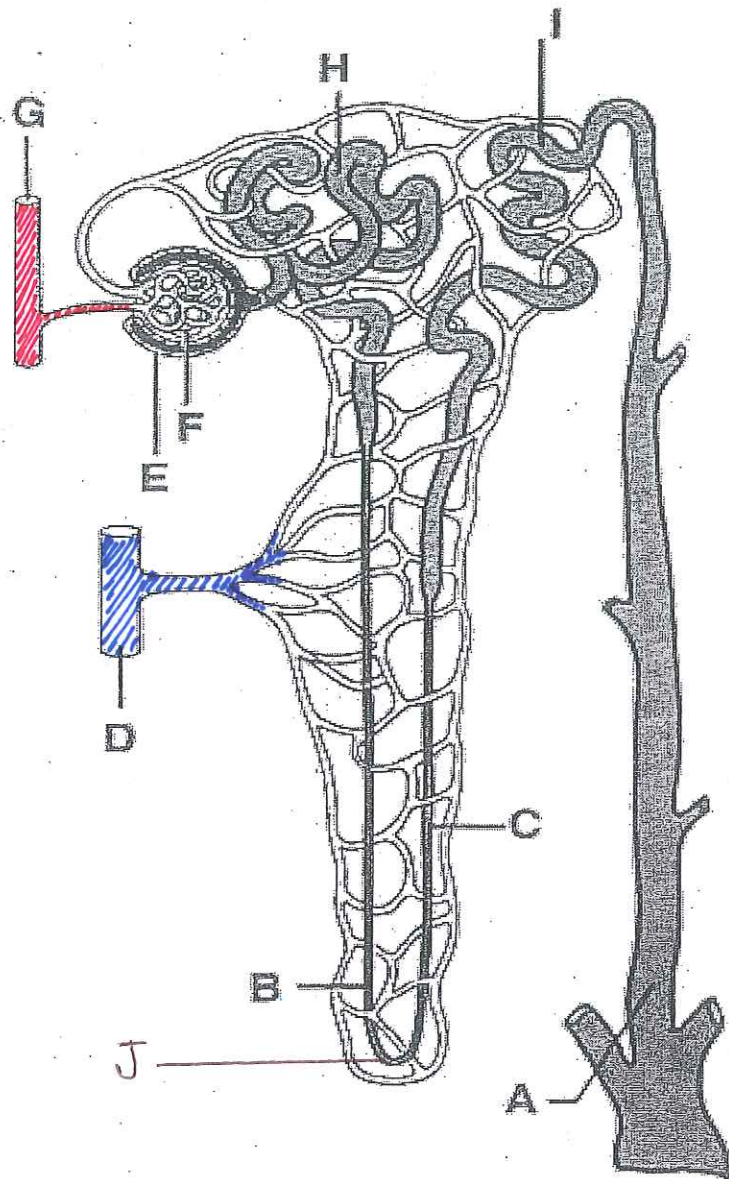




- A Collecting tubule
- B Descending limb
- C Ascending limb
- D Renal Vein
- E Bowman's Capsule
- F Glomerulus
- G Renal Artery
- H Proximal Convoluted tubule
- I Distal Convoluted tubule
- J Loop of Henle